

# 症例1

くまもと森都総合病院  
前田有香

# 症例1

【年齢・性別】 70歳代 男性

【主訴】 特になし

【現病歴】 10年前より拡張型心筋症でN病院でfollow中であった。2019年12月より徐々に白血球数と血小板数の増加傾向を認めたため、当院血液内科に紹介となった。

【既往歴】 拡張型心筋症 脳梗塞

# 検査所見

## 生化学検査

TP	8.1g/dL	Ferr	2041ng/mL
ALB	3.9g/dL	BUN	22.2mg/dL
T-Bil	0.4mg/dL	CRE	1.22mg/dL
AST	28U/L	UA	6.9mg/dL
ALT	23U/L	Na	139mEq/L
ALP	257U/L	K	4.8mEq/L
LDH	460U/L	Cl	103mEq/L
$\gamma$ -GTP	296U/L	CRP	0.96mg/dL
CK	57U/L		

## 血液検査

WBC	$19.91 \times 10^3 / \mu\text{L}$
RBC	$3.94 \times 10^6 / \mu\text{L}$
Hb	13.7g/dL
Ht	42.8%
MCV	108.6fL
MCH	34.8Pg
MCHC	32.0g/dL
PLT	$552 \times 10^3 / \mu\text{L}$



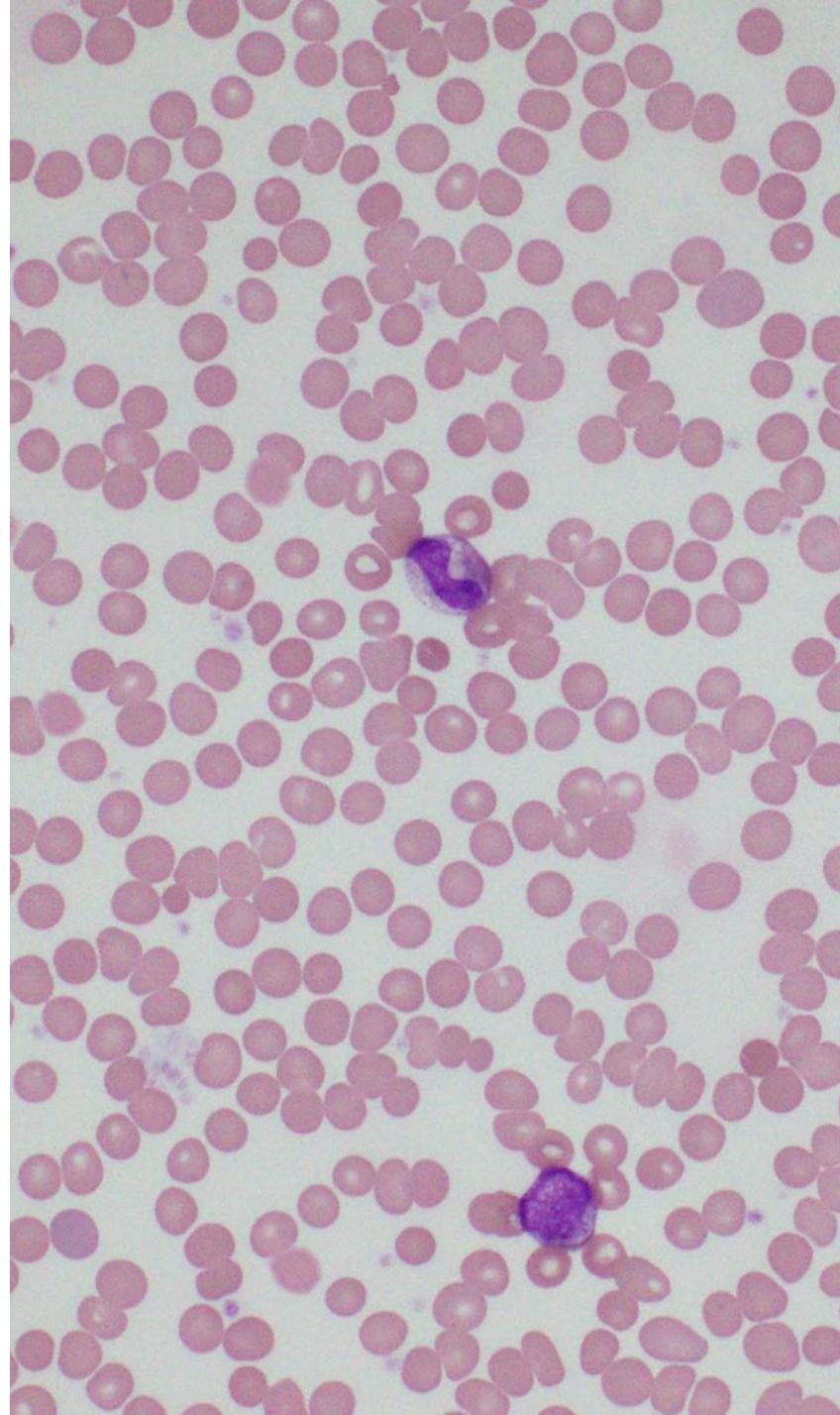

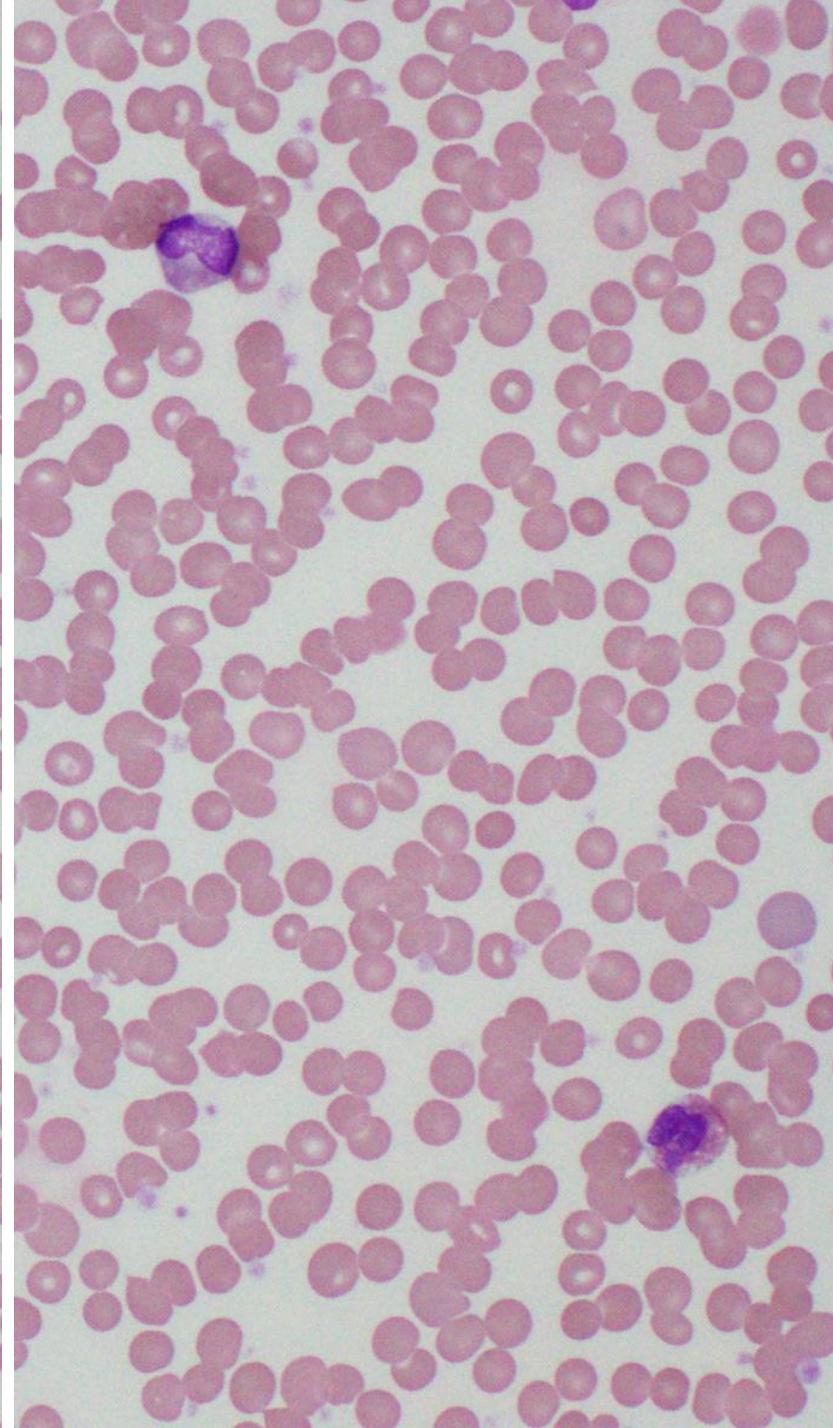

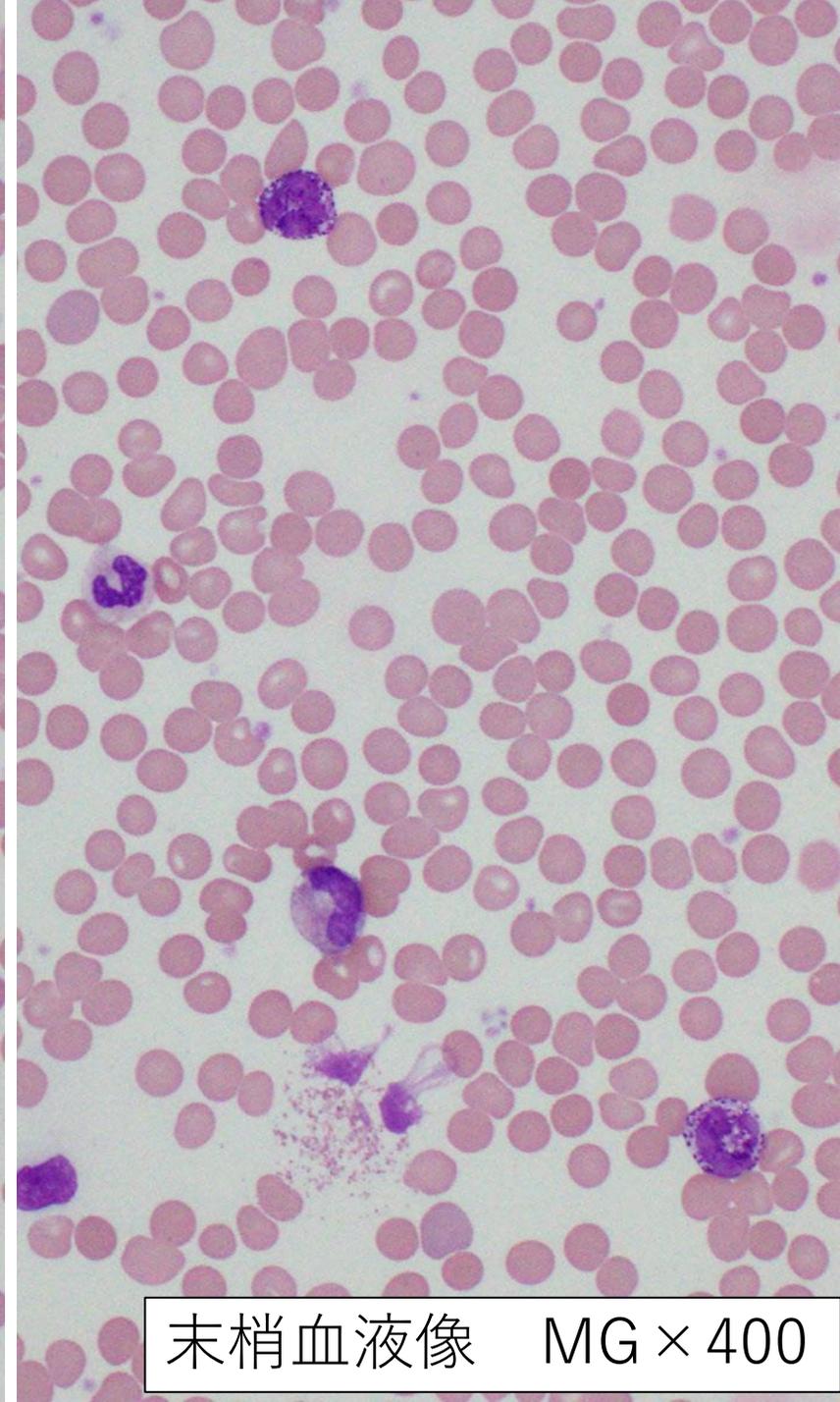

末梢血液像 MG × 400

# 末梢血液像

## MG × 1000

### 末梢血分類

Baso	7.0%
Eo	2.0%
Myelo	4.0%
Meta	7.0%
Stab	6.0%
Seg	53.0%
Lympho	14.0%
Mono	6.0%
Aty-Ly	1.0%



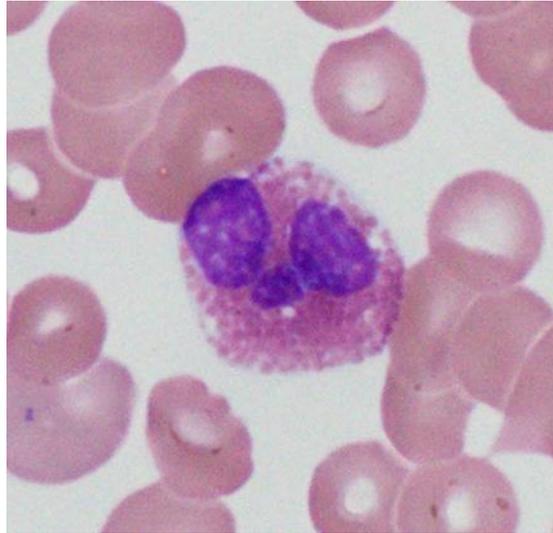

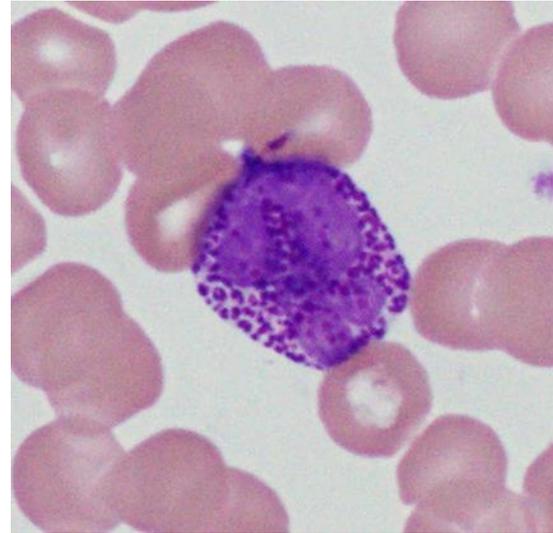

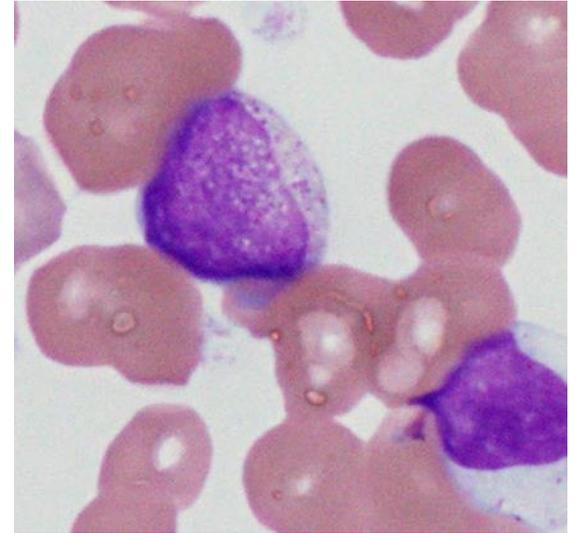

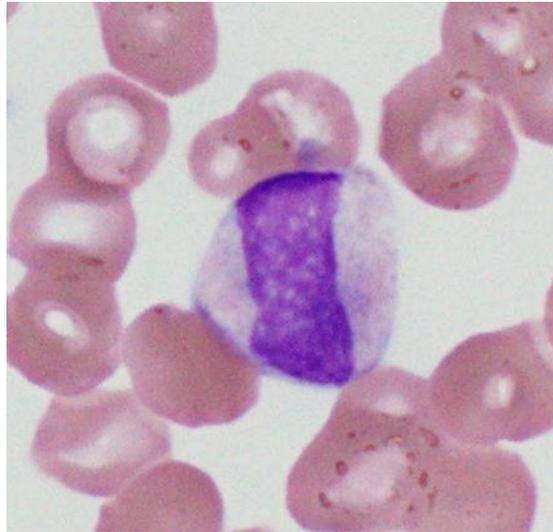

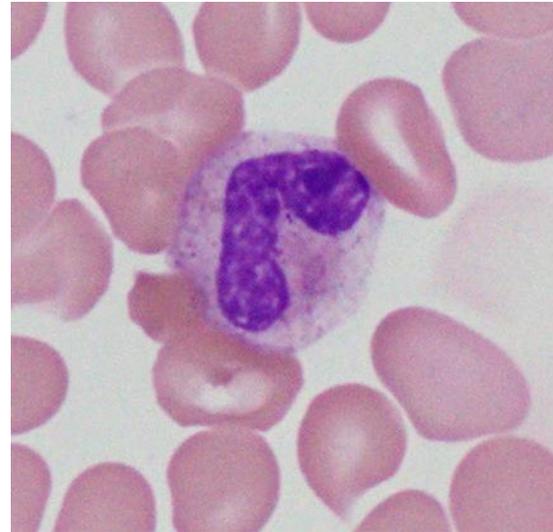

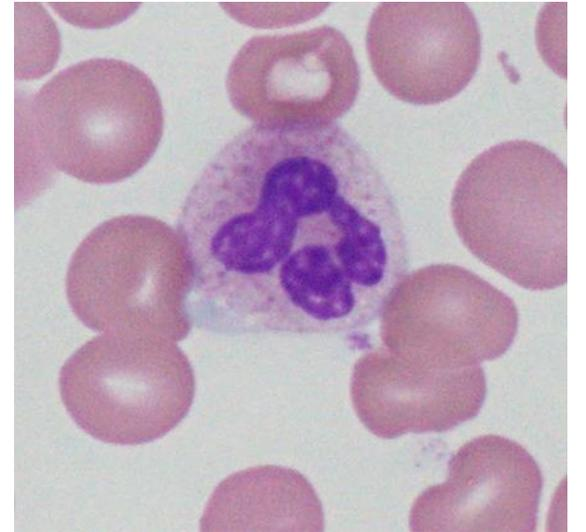

骨髓像 MG × 200





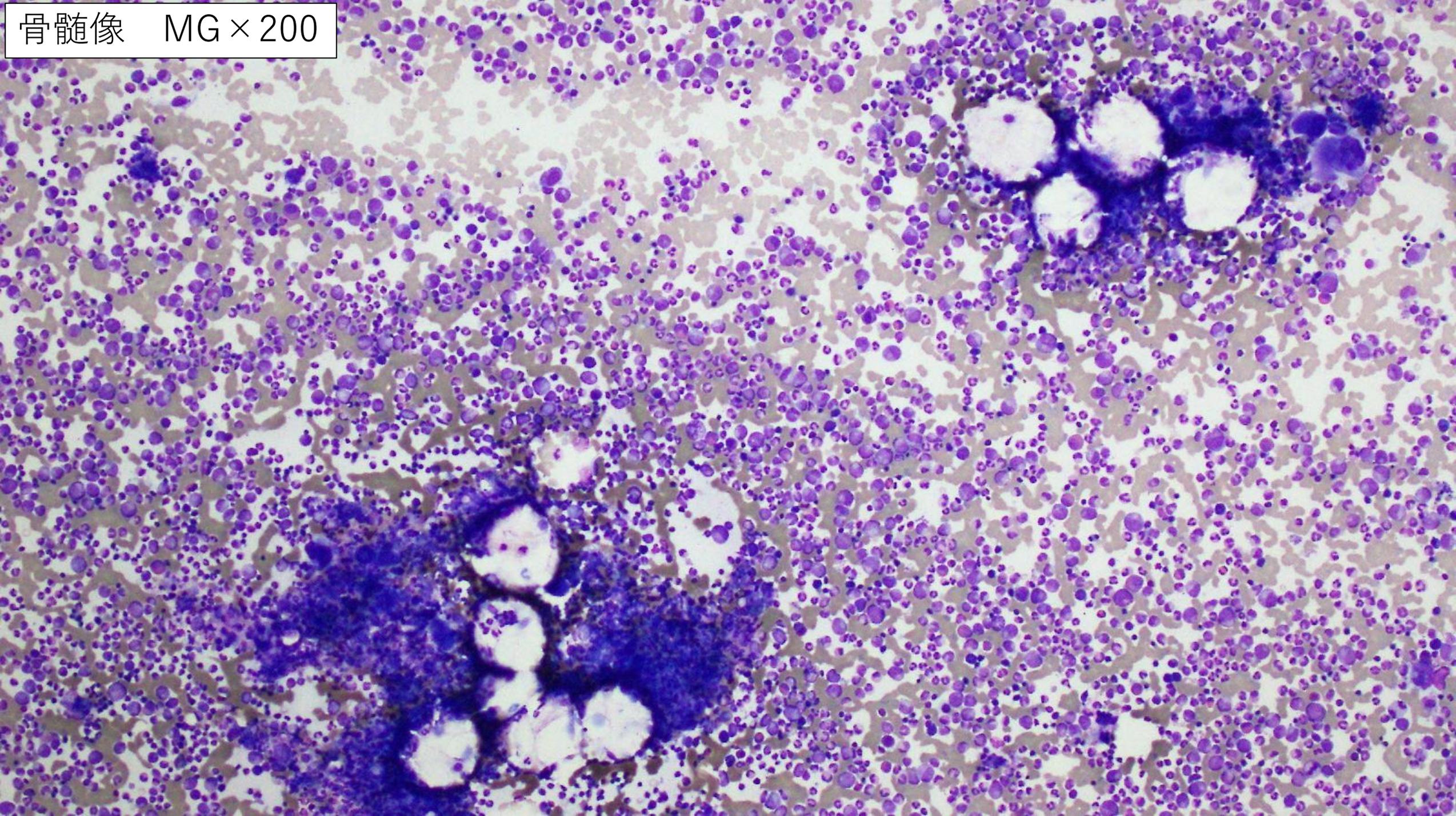

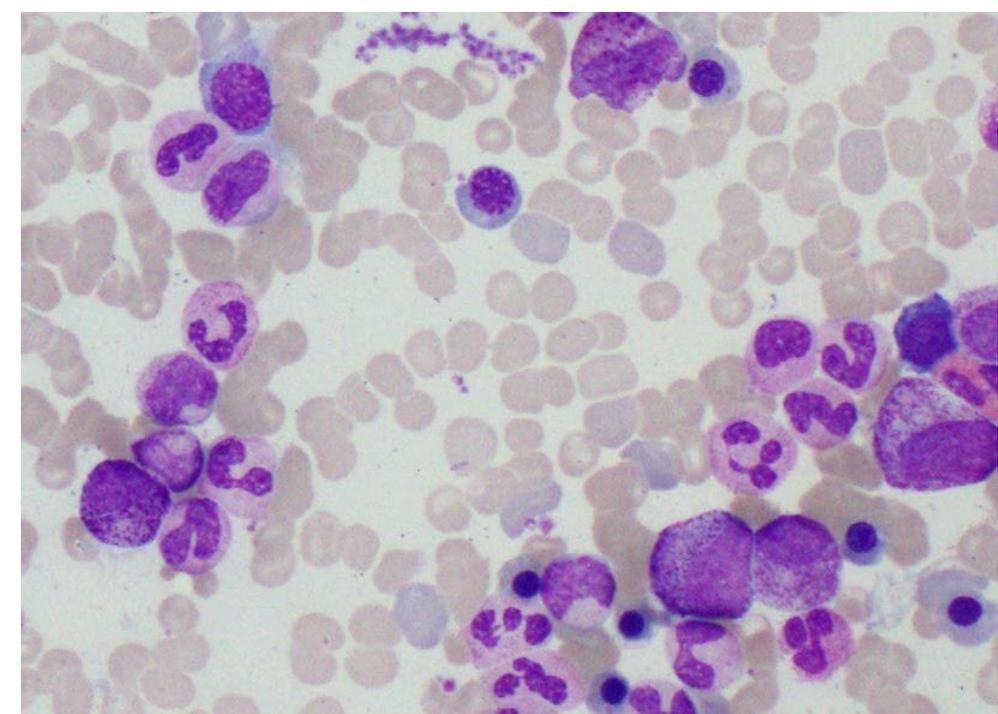

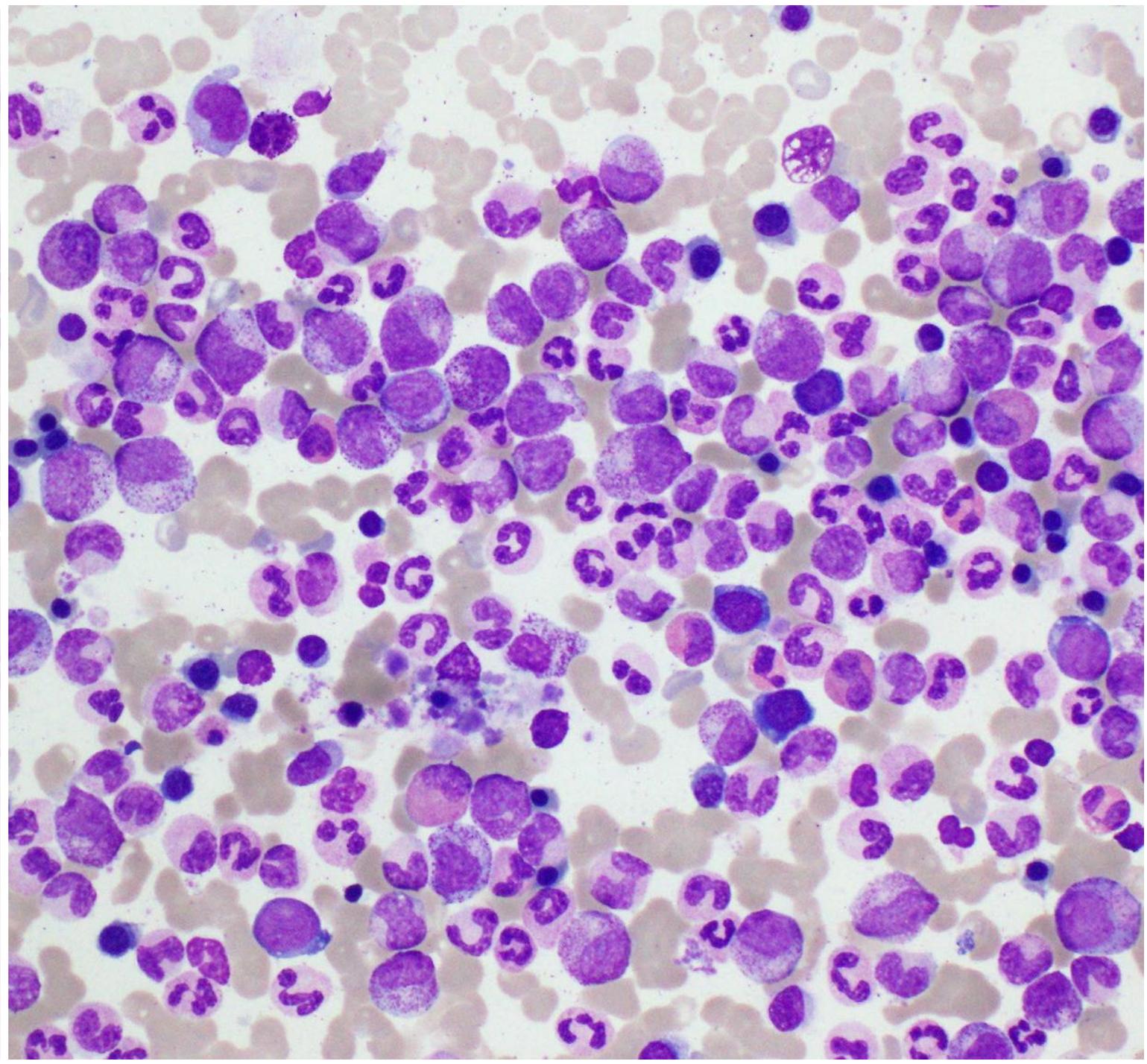

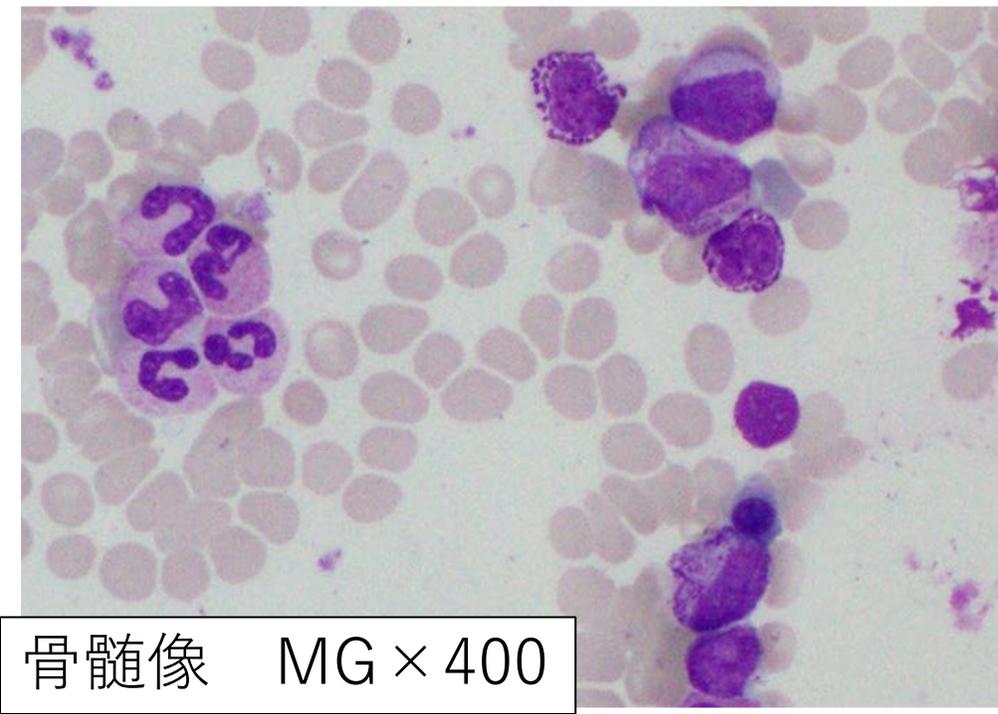

骨髓像 MG × 400

骨髓像 MG × 1000

